

Copyright © 2007 Pearson Education, Inc., publishing as Benjamin Cummings.

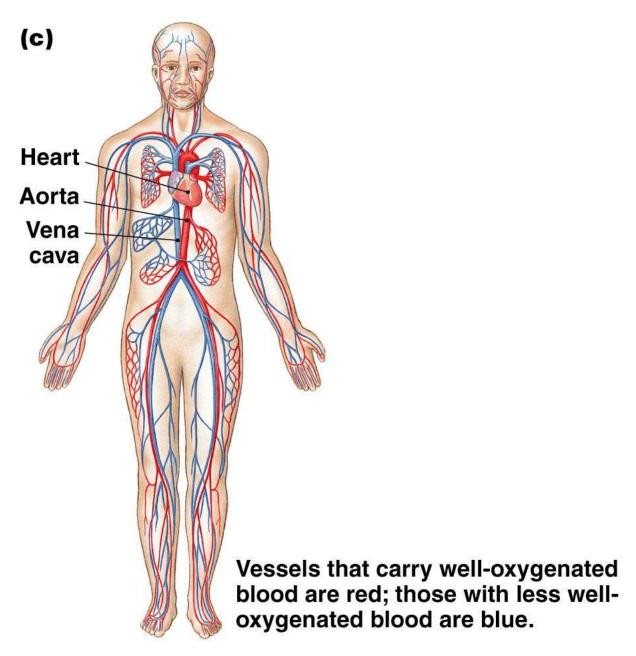

(a) The heart lies in the center of the thorax.

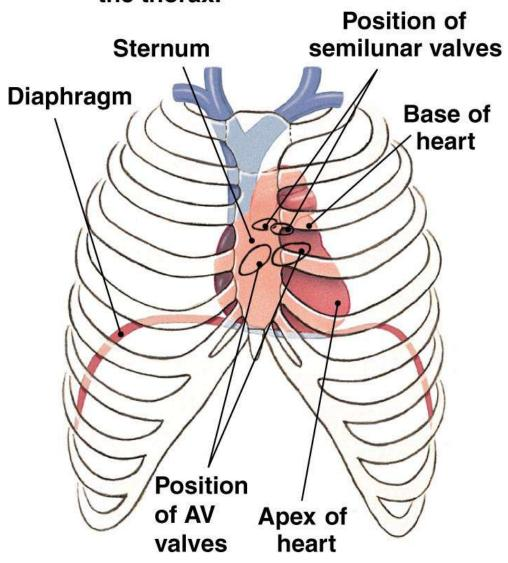

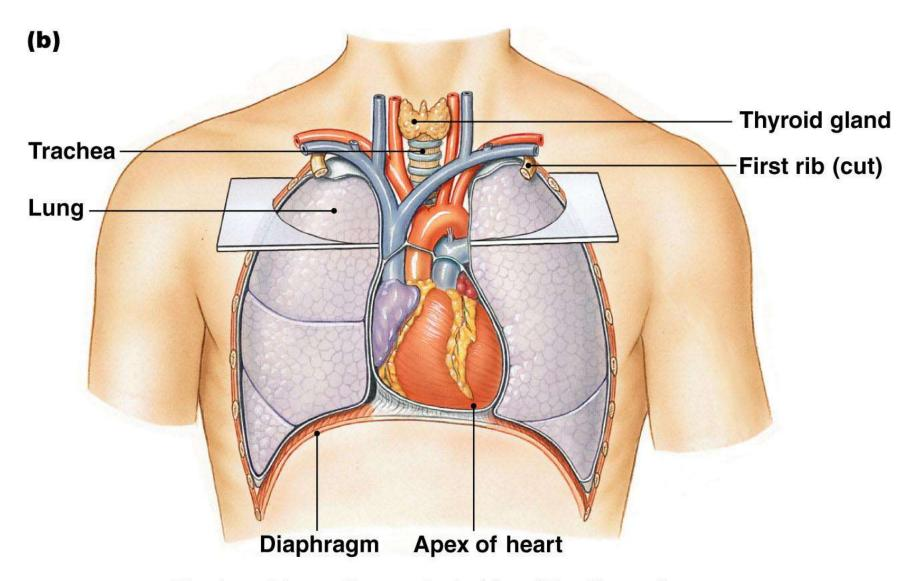

The heart is on the ventral side of the thoracic cavity, sandwiched between the lungs.

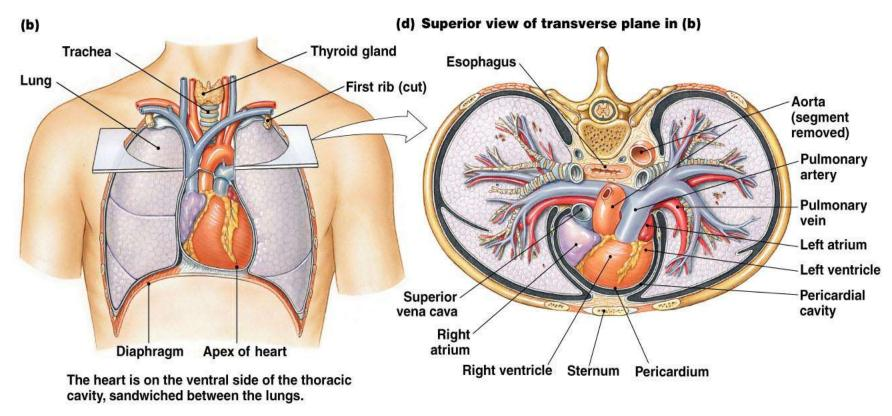

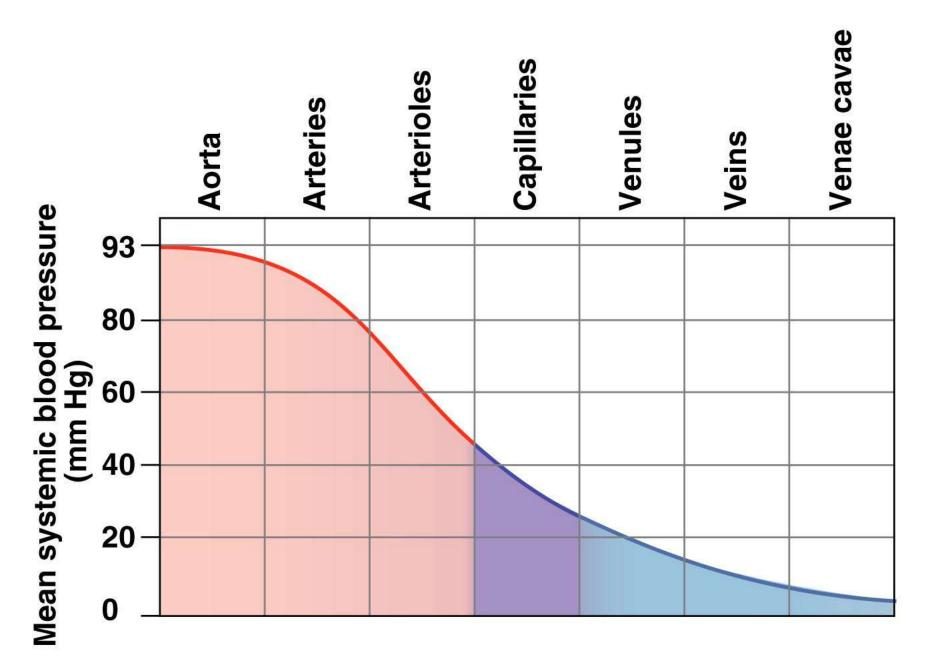

(e)

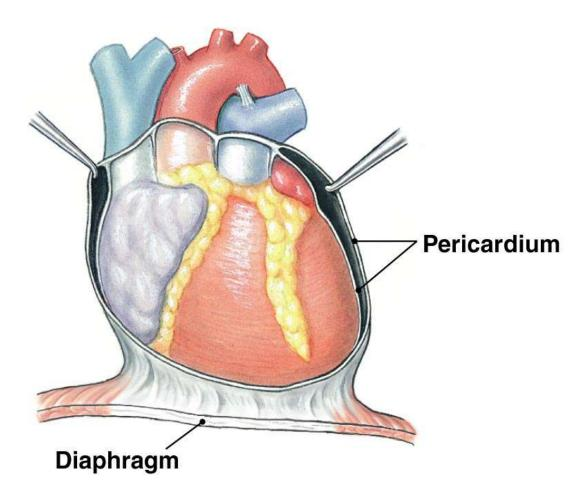

The heart is encased within a membranous fluid-filled sac, the pericardium.

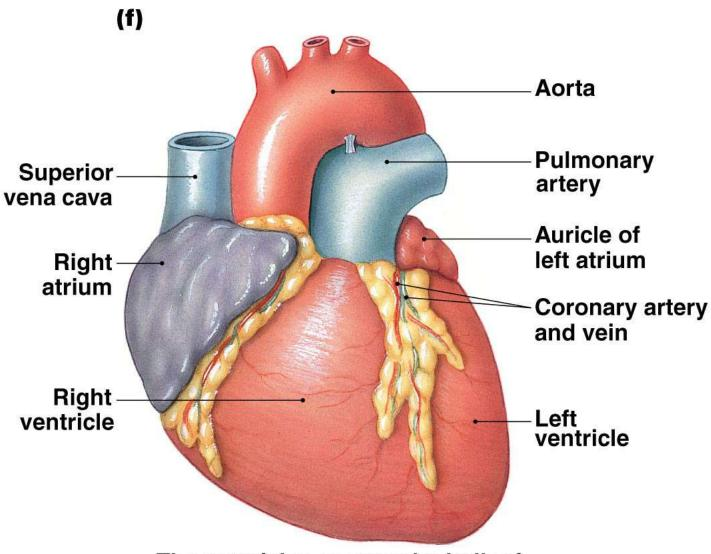

The ventricles occupy the bulk of the heart. The arteries and veins all attach to the base of the heart.

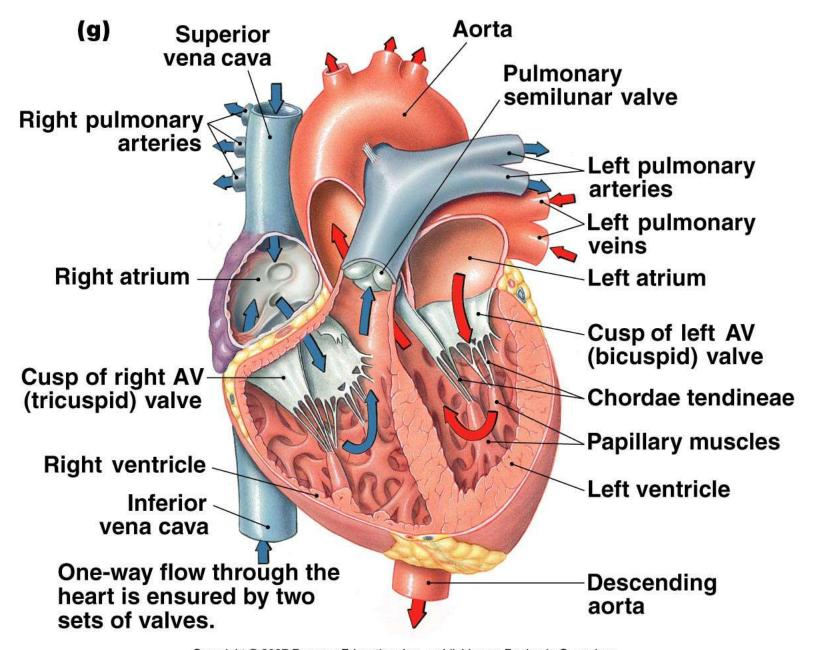

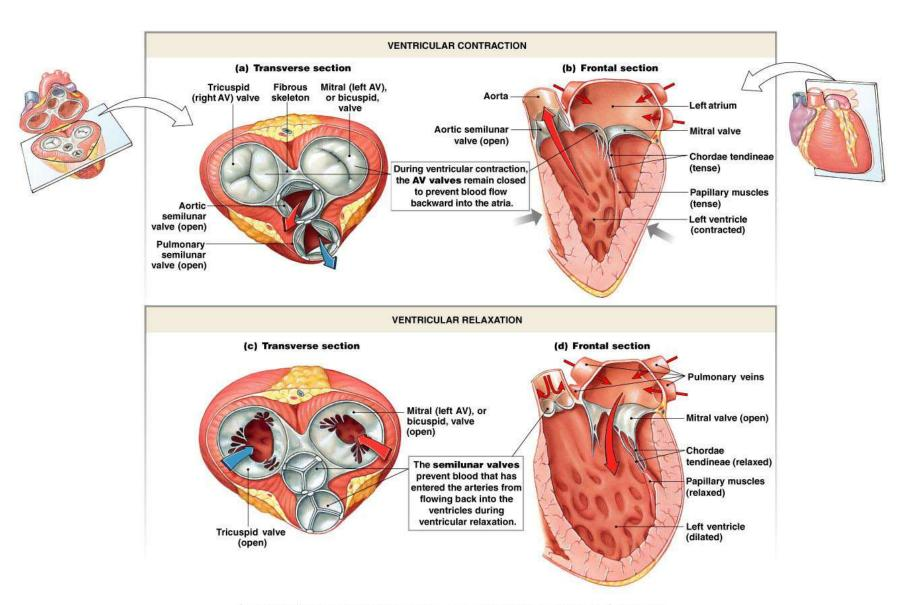

Copyright © 2007 Pearson Education, Inc., publishing as Benjamin Cummings.

(a) The spiral arrangement of ventricular muscle allows ventricular contraction to squeeze the blood upward from the apex of the heart.

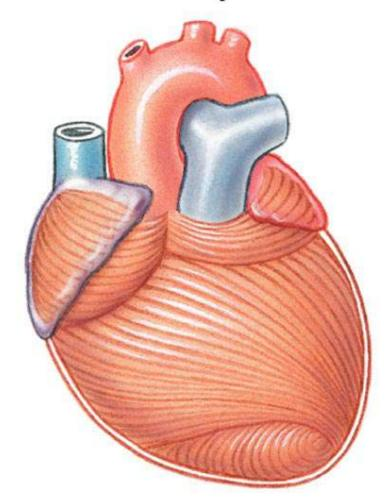

Copyright © 2007 Pearson Education, Inc., publishing as Benjamin Cummings.

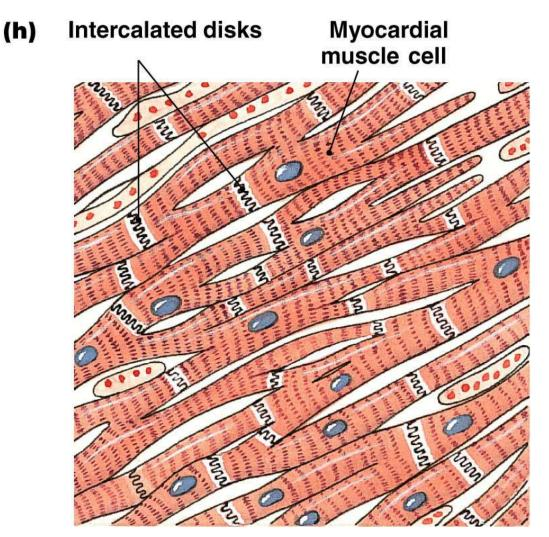

Myocardial muscle cells are branched, have a single nucleus, and are attached to each other by specialized junctions known as intercalated disks.

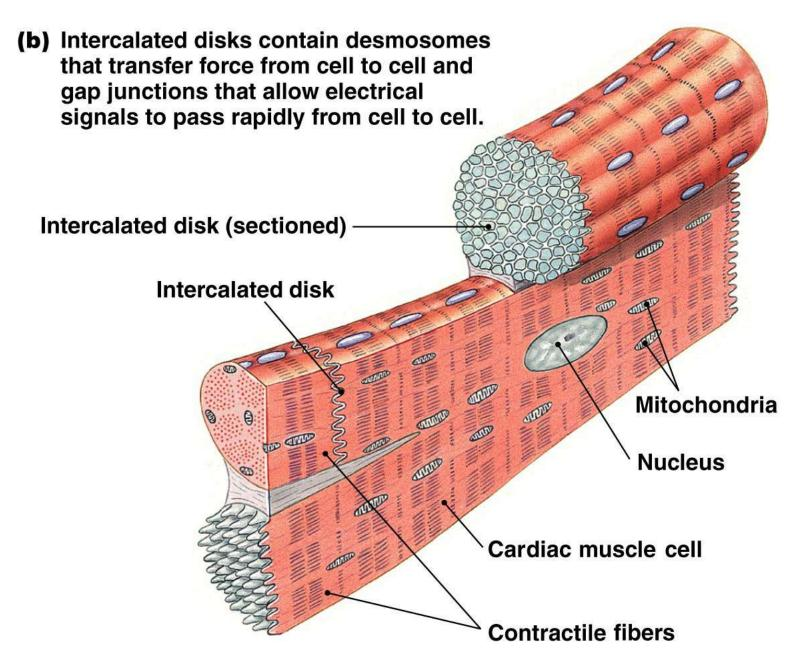

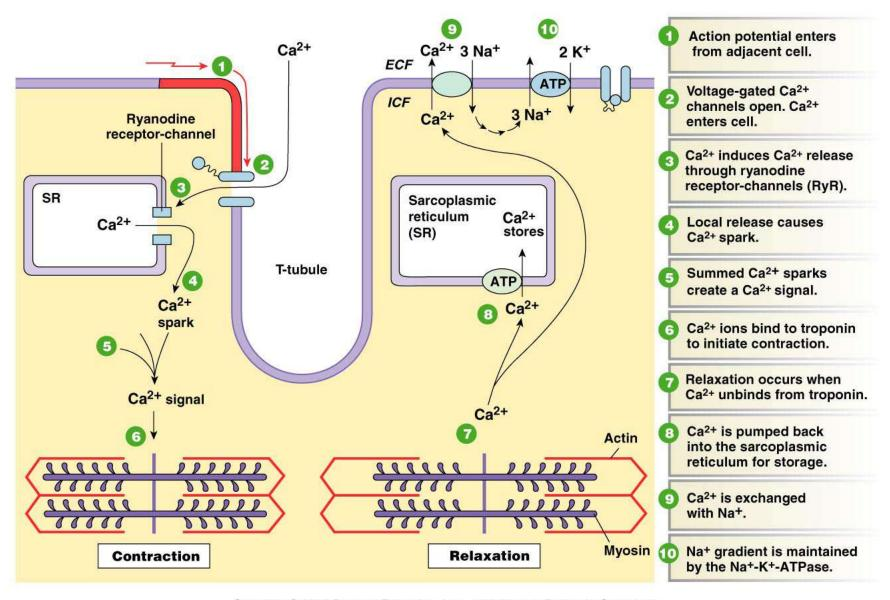

Copyright © 2007 Pearson Education, Inc., publishing as Benjamin Cummings.

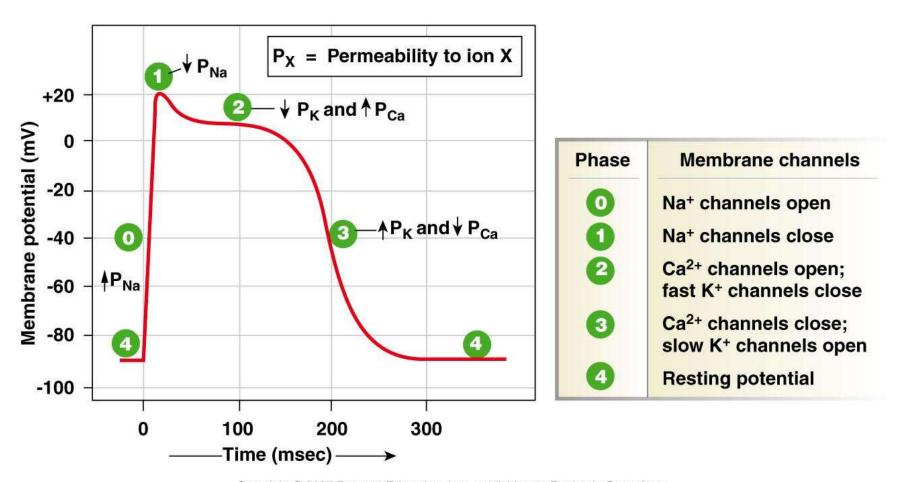

Copyright © 2007 Pearson Education, Inc., publishing as Benjamin Cummings.

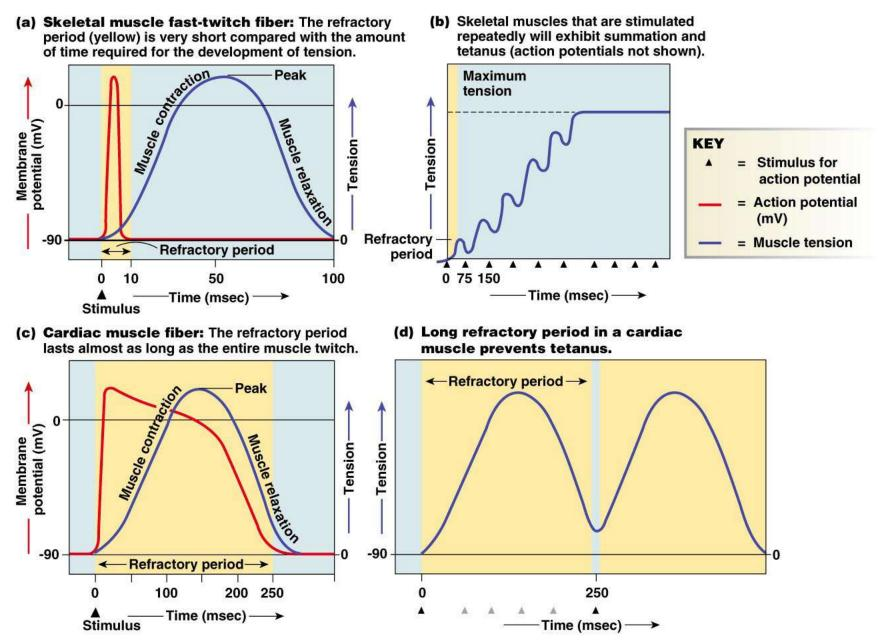

Copyright © 2007 Pearson Education, Inc., publishing as Benjamin Cummings.

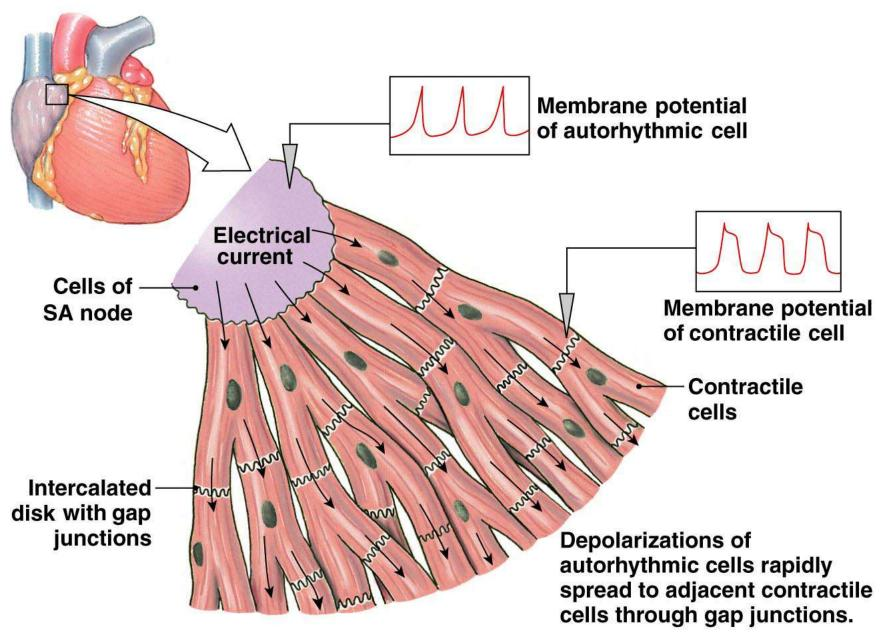

(a) The pacemaker potential gradually becomes less negative until it reaches threshold, triggering an action potential.

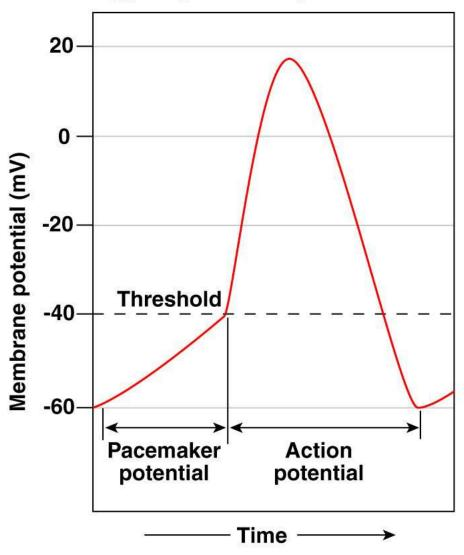

(b) Ion movements during an action and pacemaker potential

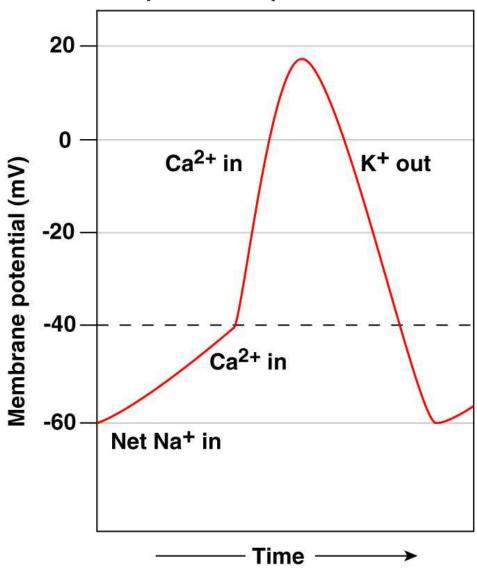

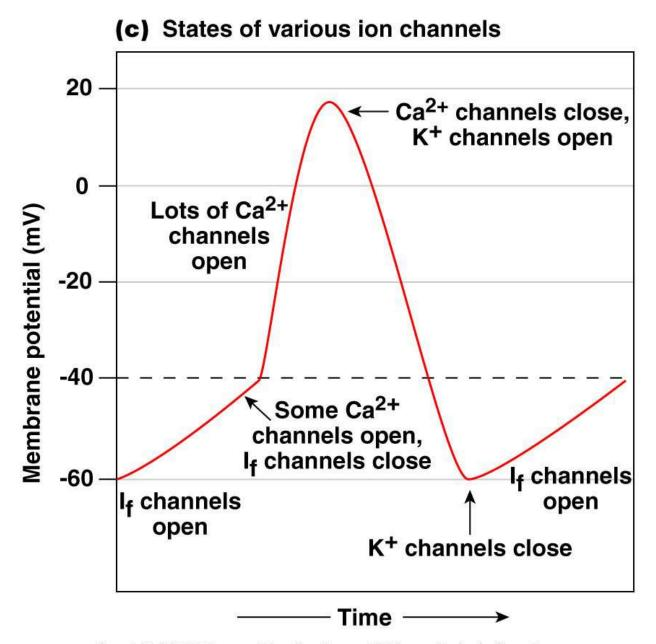

(a) Sympathetic stimulation and epinephrine depolarize the autorhythmic cell and speed up the depolarization rate, increasing the heart rate.

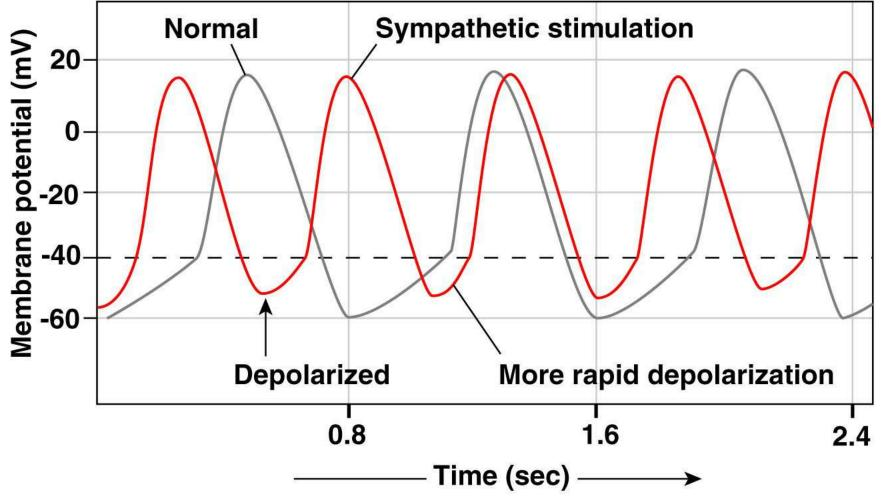

(b) Parasympathetic stimulation hyperpolarizes the membrane potential of the autorhythmic cell and slows depolarization, decreasing the heart rate.

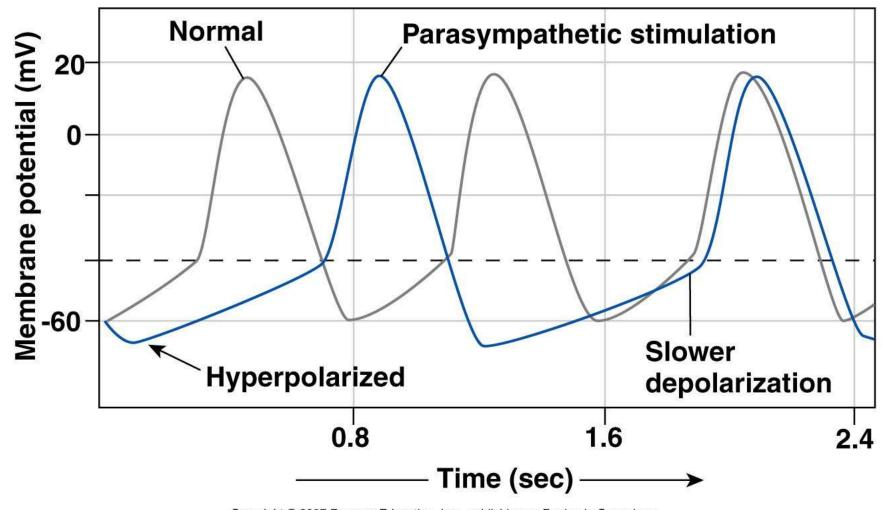

Comparison of Action Potentials in Cardiac and Skeletal Muscle **TABLE 14-3** SKELETAL MUSCLE CONTRACTILE MYOCARDIUM AUTORHYTHMIC MYOCARDIUM Membrane potential Stable at -70 mV Stable at -90 mV Unstable pacemaker potential; usually starts at -60 mV Net Na⁺ entry through Net Na⁺ entry through I_f channels; **Events leading to** Depolarization enters reinforced by Ca2+ entry threshold potential ACh-operated channels via gap junctions Rising phase of Na⁺ entry Ca2+ entry Na⁺ entry action potential Repolarization phase Rapid; caused by K⁺ efflux Extended plateau caused Rapid; caused by K⁺ efflux by Ca2+ entry; rapid phase caused by K+ efflux Due to excessive K⁺ efflux at high None; resting potential is None; when repolarization hits Hyperpolarization K⁺ permeability when K⁺ channels -90 mV, the equilibrium -60 mV, the I_f channels open potential for K+ close; leak of K⁺ and Na⁺ again restores potential to resting state Short: 1-2 msec Extended: 200+ msec Variable; generally 150+ msec **Duration of action** potential Refractory period Generally brief Long because resetting of Na⁺ None channel gates delayed until end of action potential



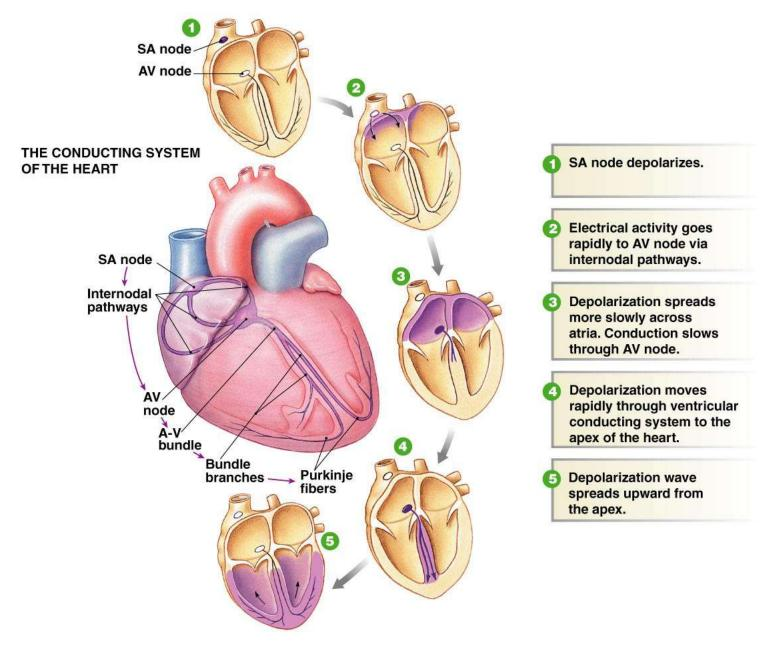

Copyright © 2007 Pearson Education, Inc., publishing as Benjamin Cummings.

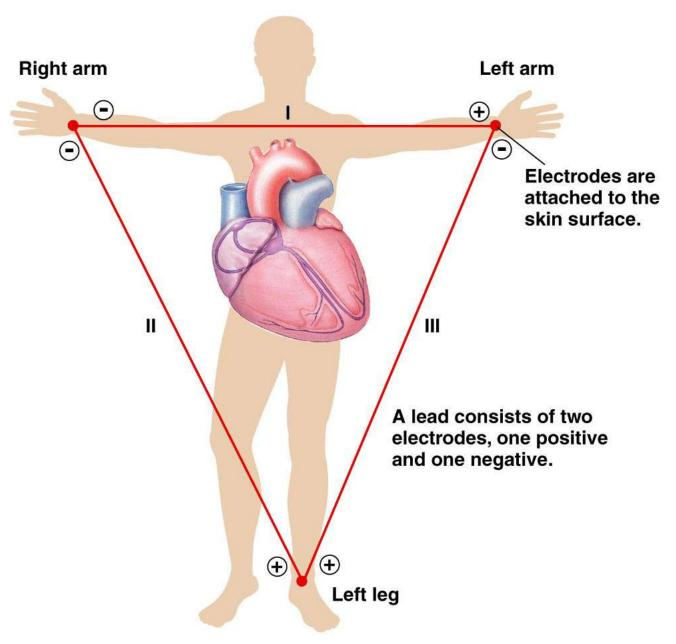

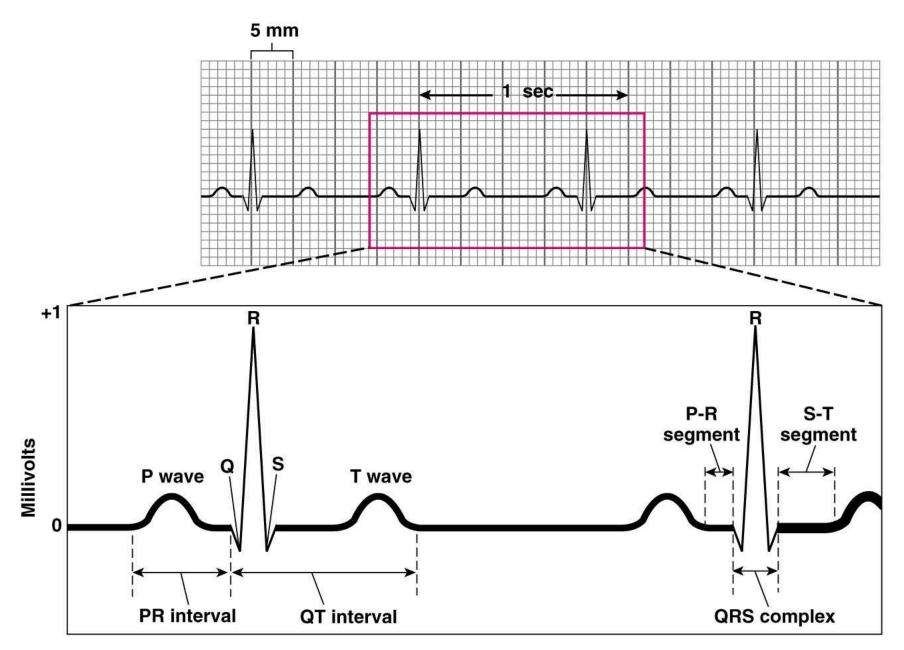

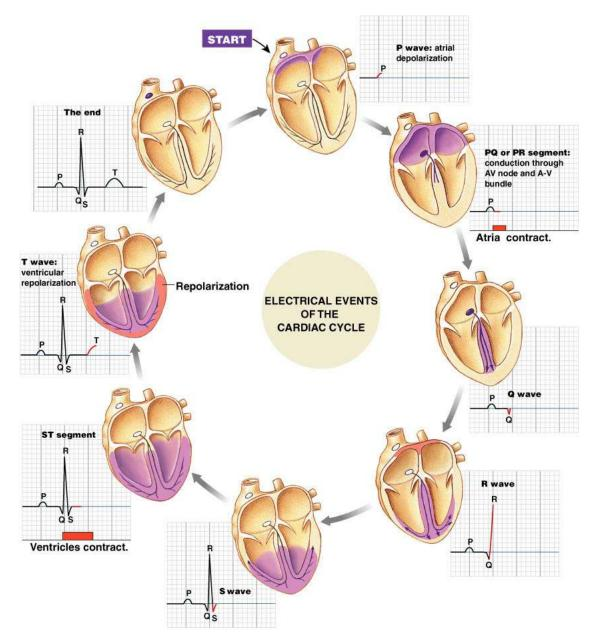

Copyright © 2007 Pearson Education, Inc., publishing as Benjamin Cummings.

Figure 14-21 - Overview (1 of 9)

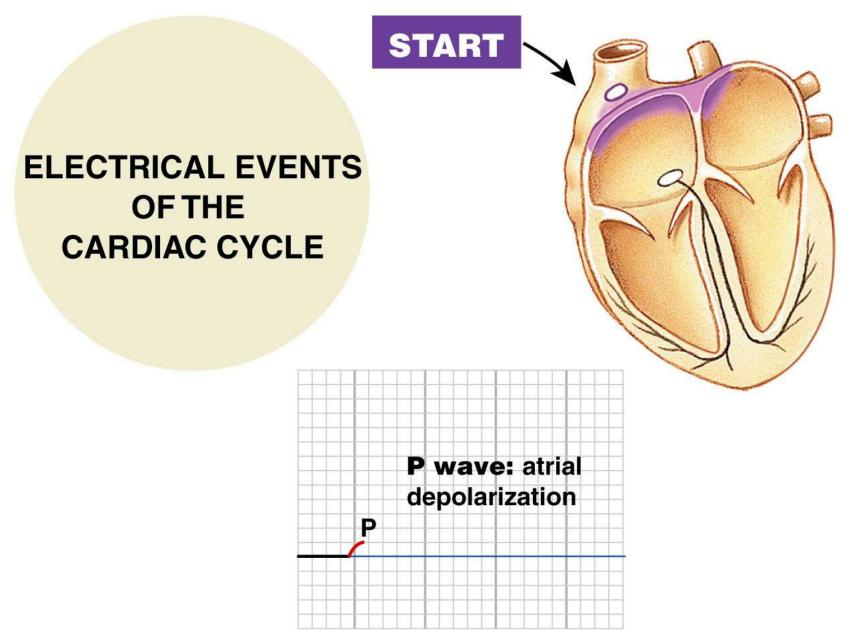

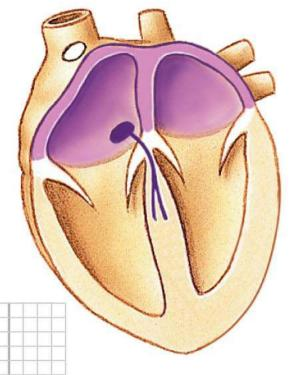

PQ or PR segment: conduction through AV node and A-V bundle

Atria contract.

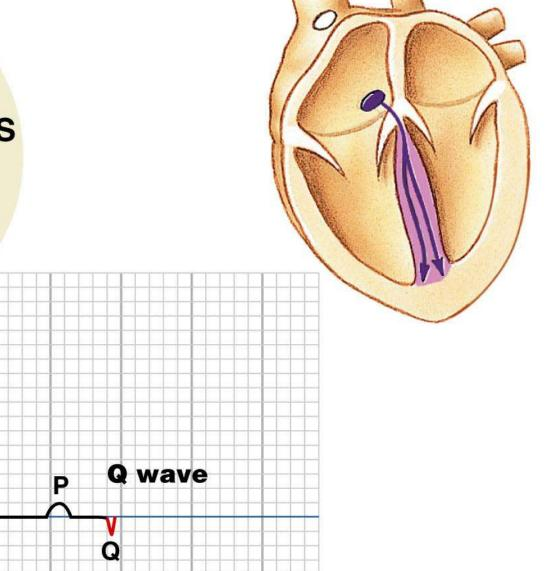

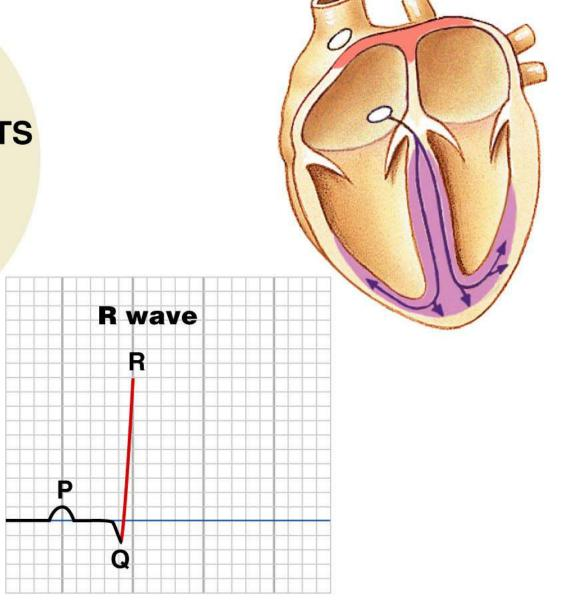

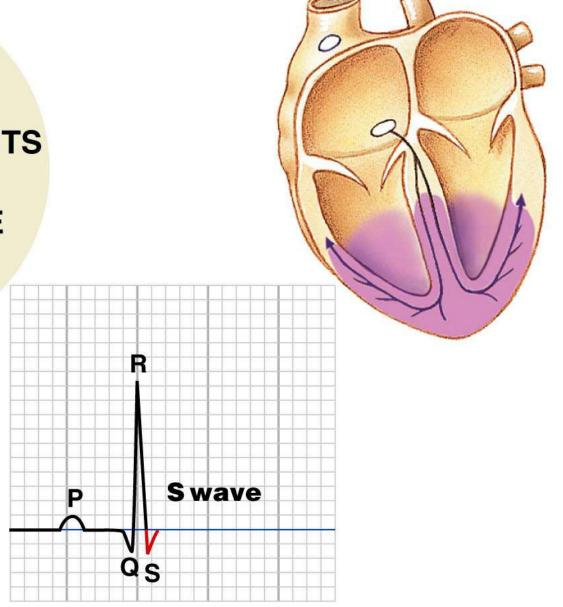

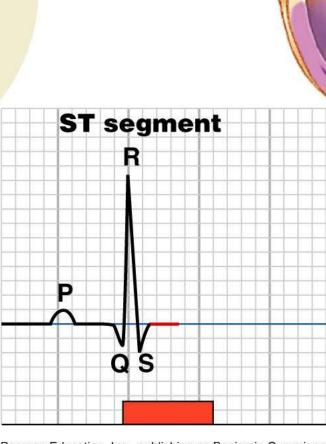

Ventricles contract.

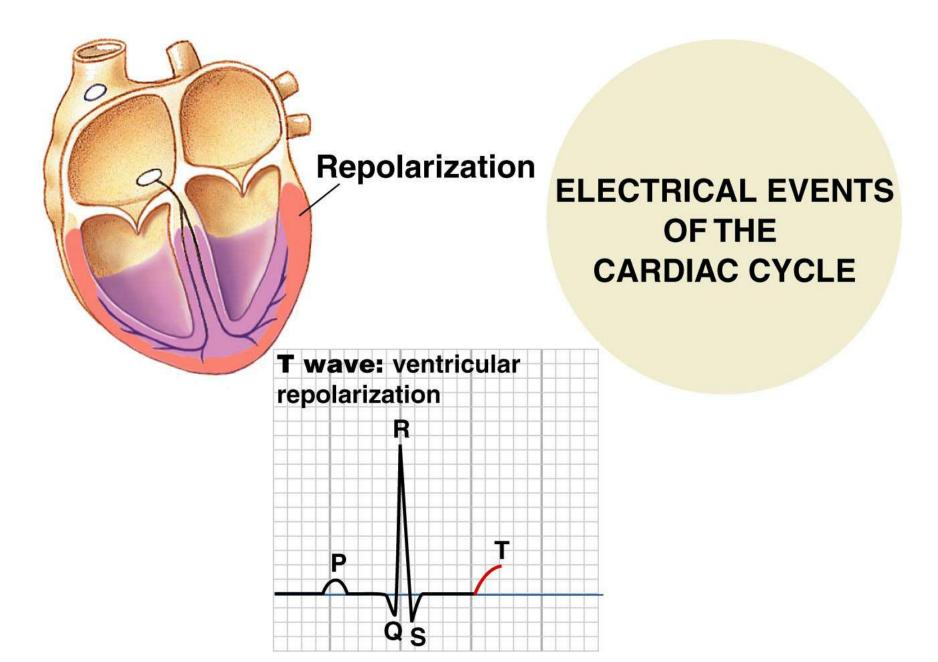

OF THE CARDIAC CYCLE

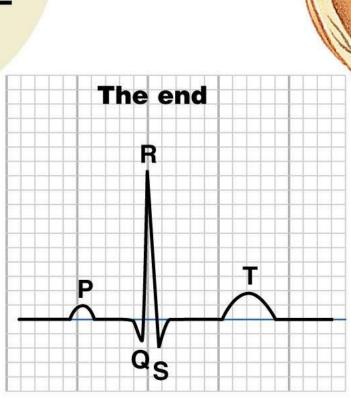

(a) Normal ECG

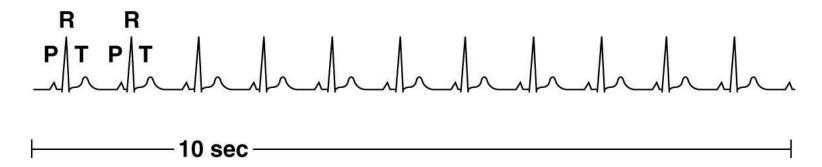

- 1. What is the rate? Is it within the normal range of 60-100 beats per minute?
- 2. Is the rhythm regular?
- 3. Are all normal waves present in recognizable form?
- 4. Is there one QRS complex for each P wave? If yes, is the P-R segment constant in length?
- 5. If there is not one QRS complex for each P wave, count the heart rate using the P waves, then count it according to the R waves. Are the rates the same? Which wave would agree with the pulse felt at the wrist?

(b) Third-degree block

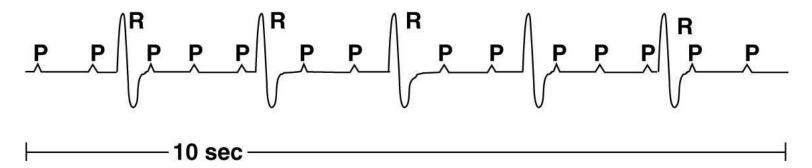

- 1. What is the rate? Is it within the normal range of 60-100 beats per minute?
- 2. Is the rhythm regular?
- 3. Are all normal waves present in recognizable form?
- 4. Is there one QRS complex for each P wave? If yes, is the P-R segment constant in length?
- 5. If there is not one QRS complex for each P wave, count the heart rate using the P waves, then count it according to the R waves. Are the rates the same? Which wave would agree with the pulse felt at the wrist?

(c) Atrial fibrillation

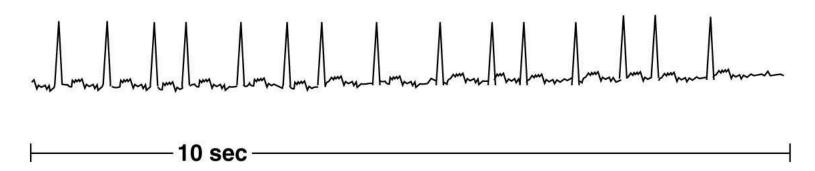

- 1. What is the rate? Is it within the normal range of 60-100 beats per minute?
- 2. Is the rhythm regular?
- 3. Are all normal waves present in recognizable form?
- 4. Is there one QRS complex for each P wave? If yes, is the P-R segment constant in length?
- 5. If there is not one QRS complex for each P wave, count the heart rate using the P waves, then count it according to the R waves. Are the rates the same? Which wave would agree with the pulse felt at the wrist?

(d) Ventricular fibrillation

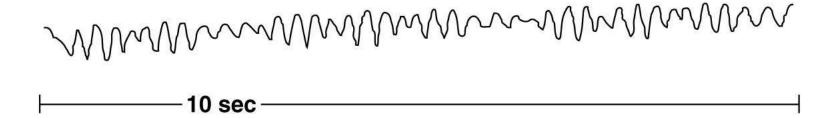

- 1. What is the rate? Is it within the normal range of 60-100 beats per minute?
- 2. Is the rhythm regular?
- 3. Are all normal waves present in recognizable form?
- 4. Is there one QRS complex for each P wave? If yes, is the P-R segment constant in length?
- 5. If there is not one QRS complex for each P wave, count the heart rate using the P waves, then count it according to the R waves. Are the rates the same? Which wave would agree with the pulse felt at the wrist?

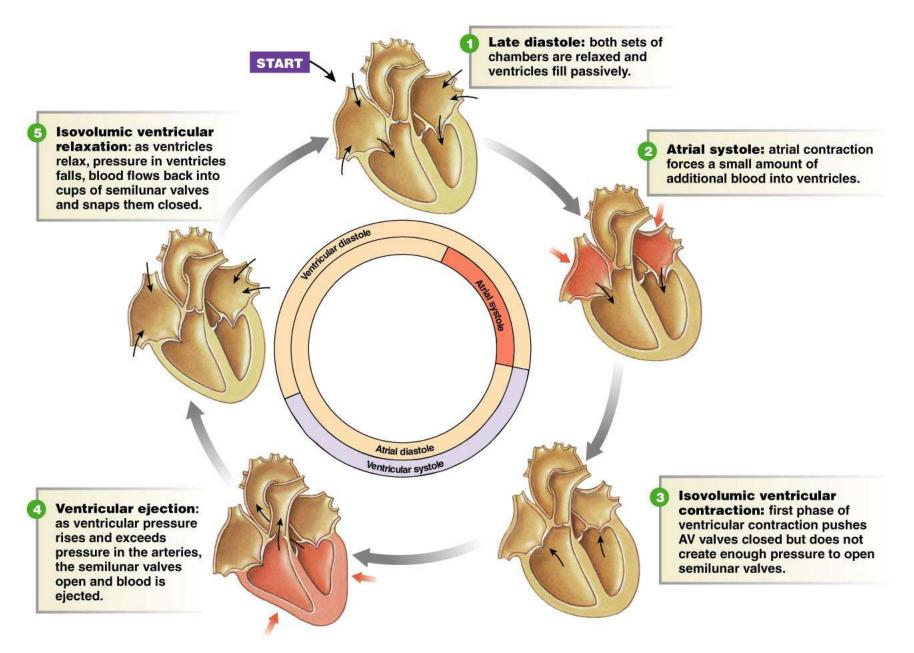

Copyright © 2007 Pearson Education, Inc., publishing as Benjamin Cummings.

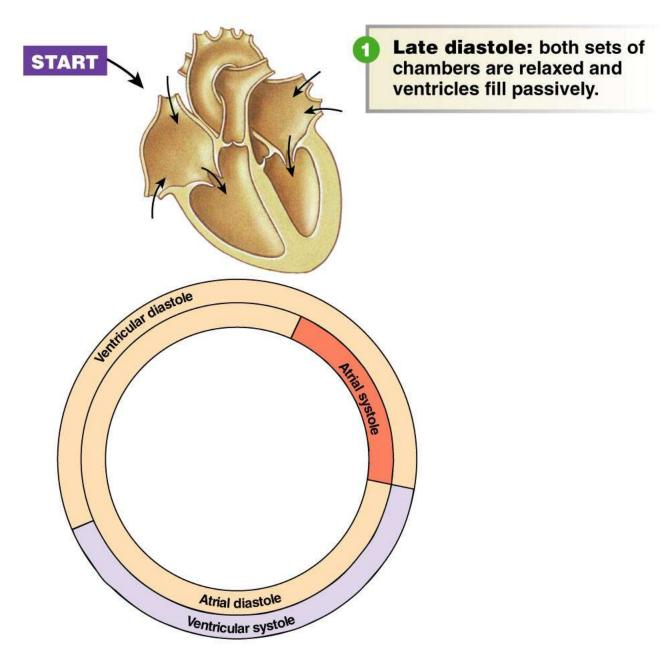

Copyright © 2007 Pearson Education, Inc., publishing as Benjamin Cummings.

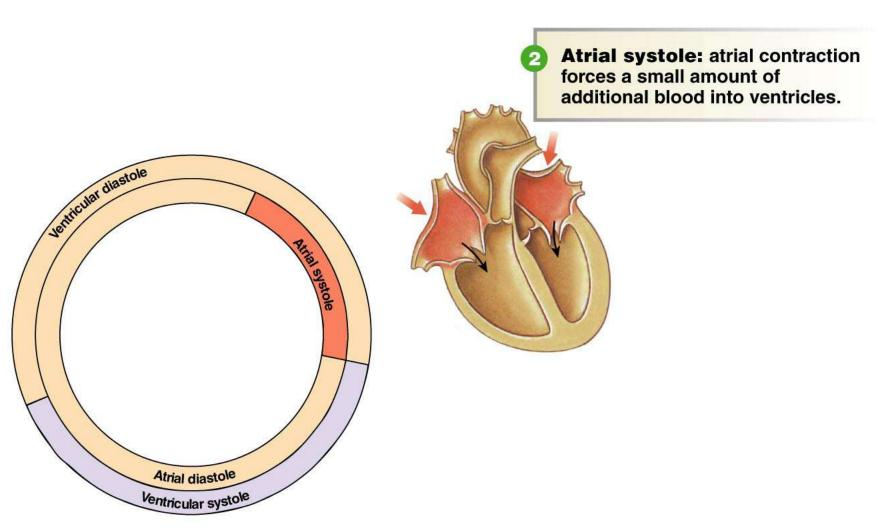

Copyright © 2007 Pearson Education, Inc., publishing as Benjamin Cummings.

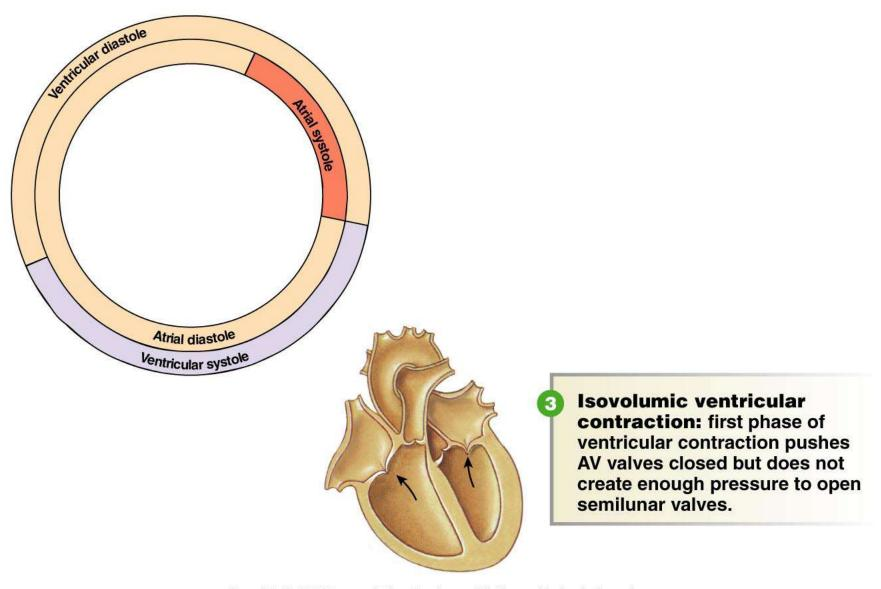

Copyright © 2007 Pearson Education, Inc., publishing as Benjamin Cummings.

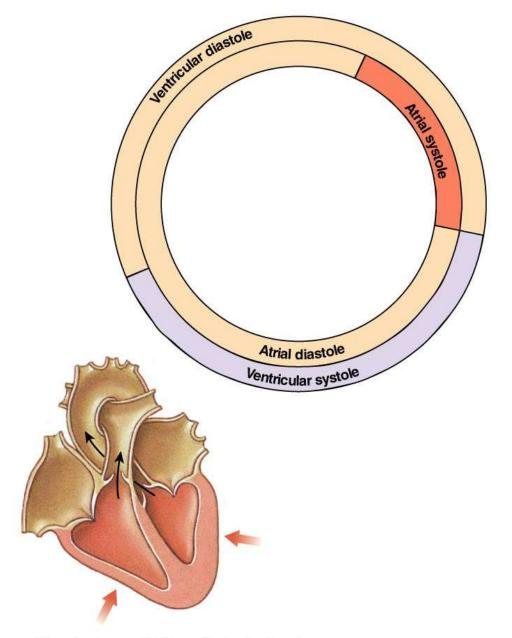

Ventricular ejection:
as ventricular pressure
rises and exceeds
pressure in the arteries,
the semilunar valves
open and blood is
ejected.

Copyright © 2007 Pearson Education, Inc., publishing as Benjamin Cummings.

Isovolumic ventricular relaxation: as ventricles relax, pressure in ventricles falls, blood flows back into cups of semilunar valves and snaps them closed.

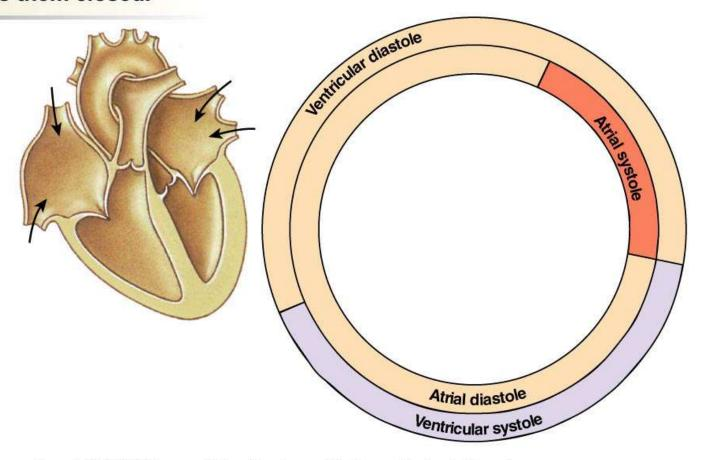

Copyright © 2007 Pearson Education, Inc., publishing as Benjamin Cummings.

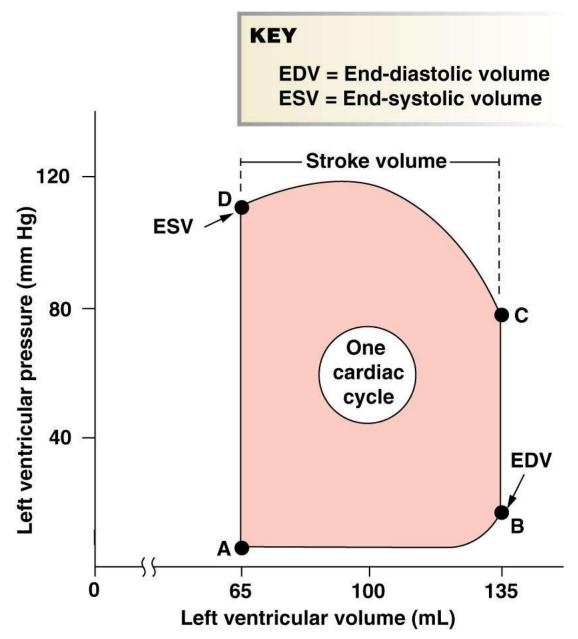

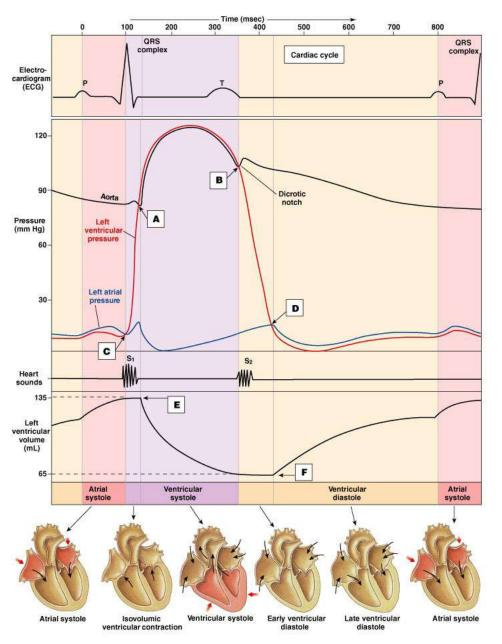

Copyright © 2007 Pearson Education, Inc., publishing as Benjamin Cummings.

Figure 14-26 – Overview (1 of 5)

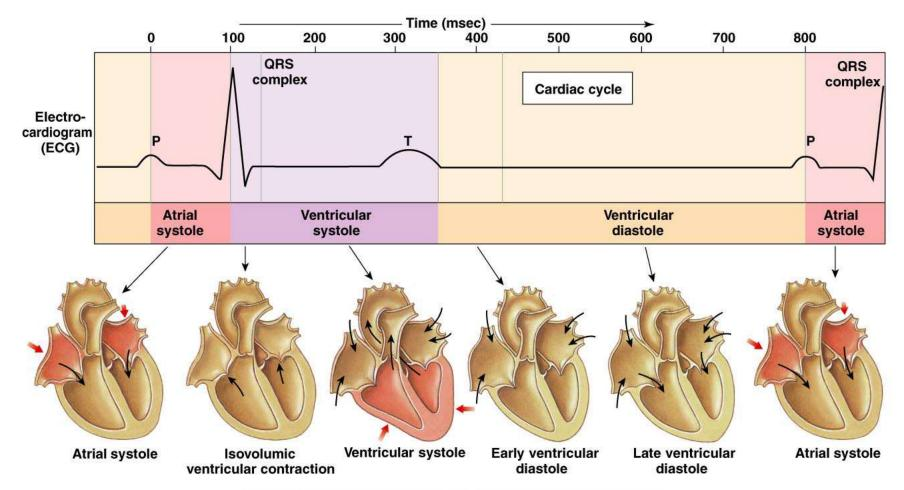

Copyright © 2007 Pearson Education, Inc., publishing as Benjamin Cummings.

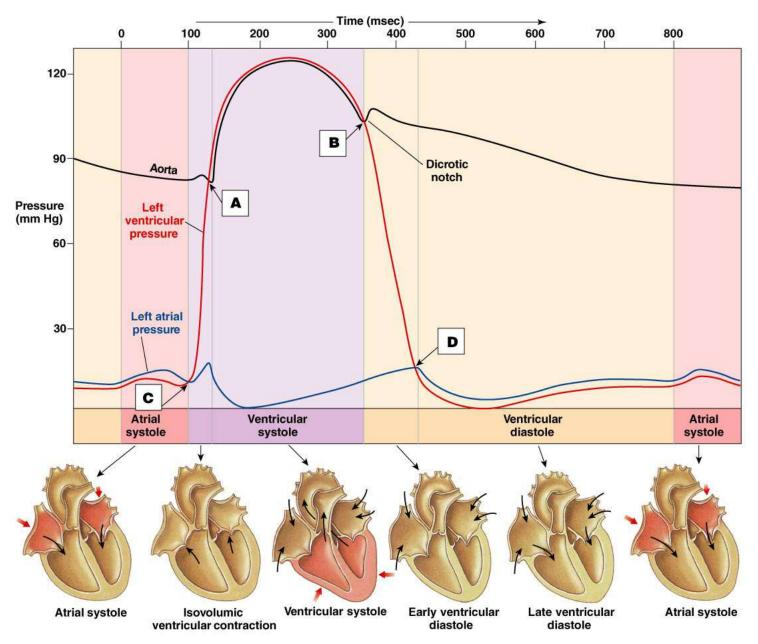

Copyright © 2007 Pearson Education, Inc., publishing as Benjamin Cummings.

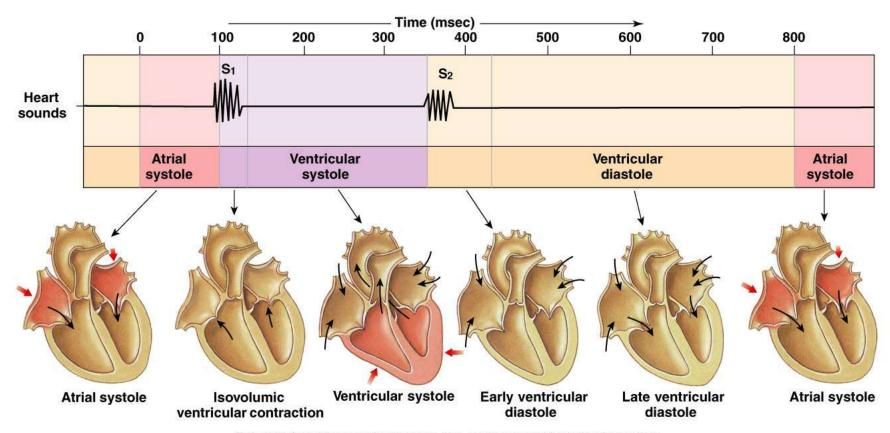

Copyright © 2007 Pearson Education, Inc., publishing as Benjamin Cummings.

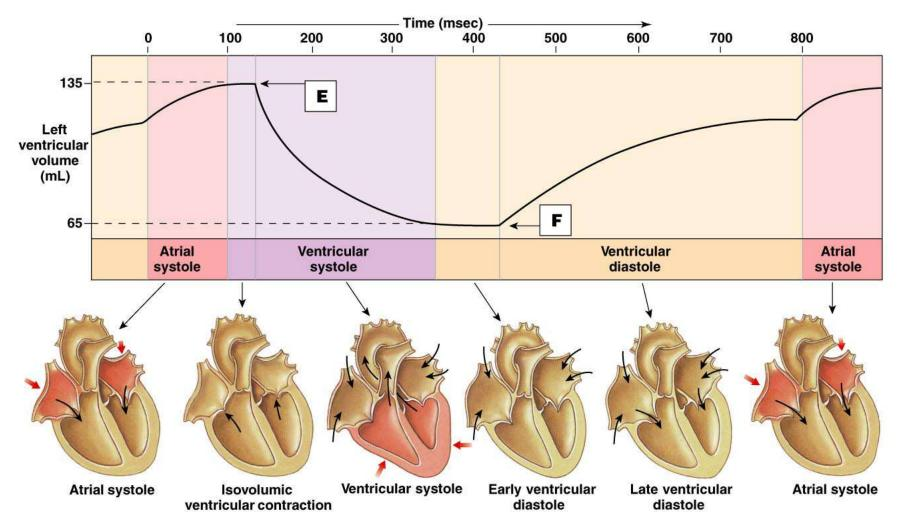

Copyright © 2007 Pearson Education, Inc., publishing as Benjamin Cummings.

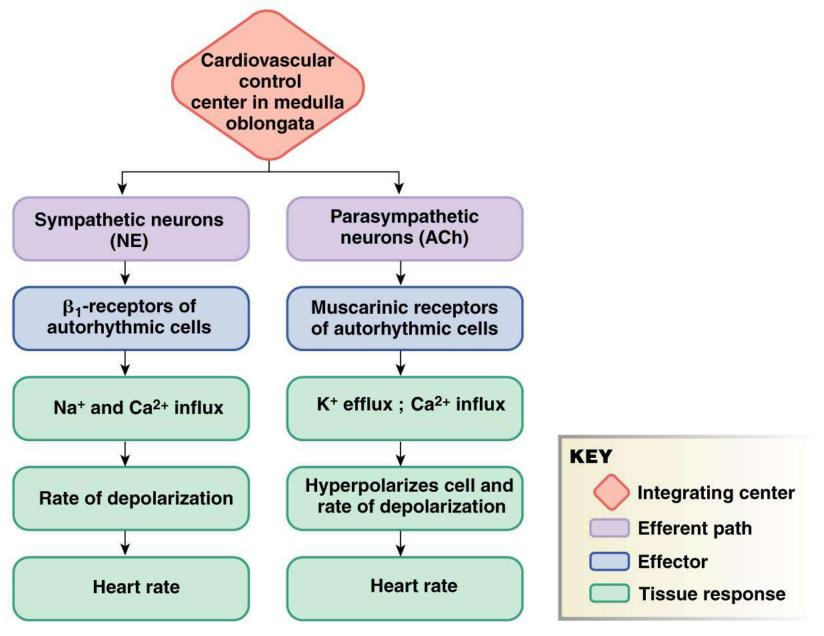

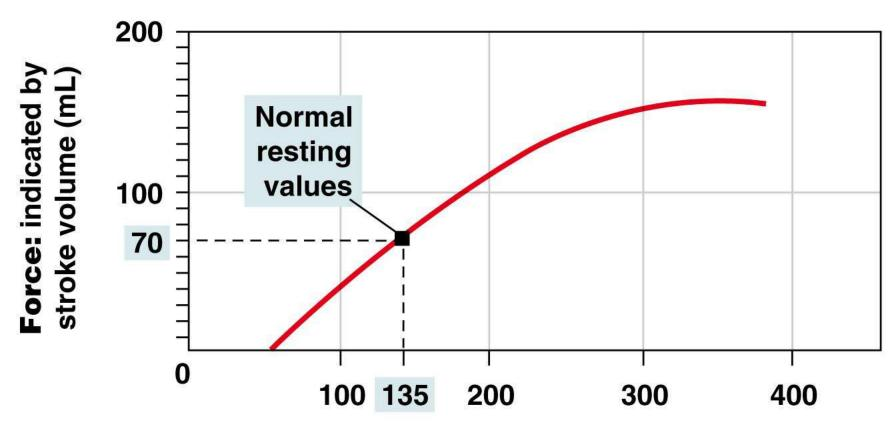

Stretch: indicated by ventricular end-diastolic volume (mL)





